Long Bone



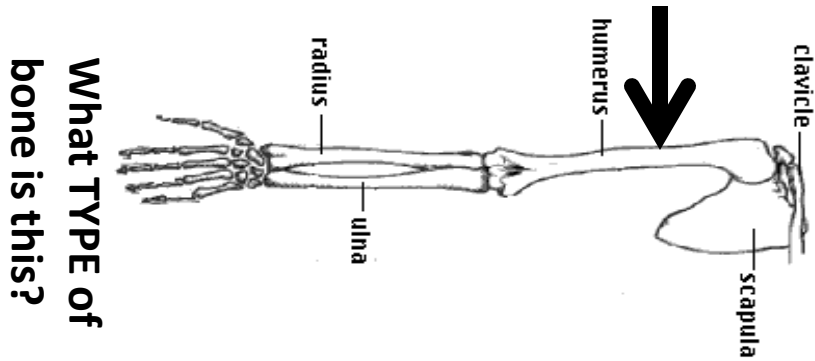

What TYPE of bone is this?

Short Bone



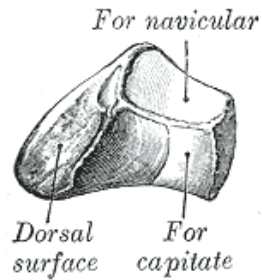

What TYPE of bone is this?

Flat Bone



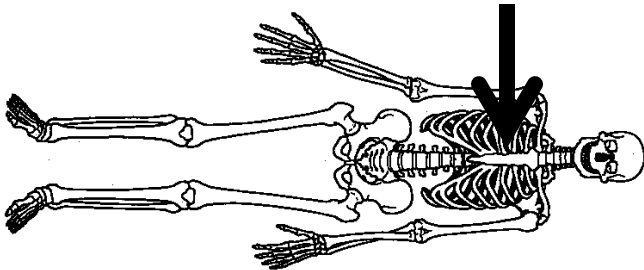

What TYPE of bone is this?
(sternum)

What TYPE
of bone is
this?
(vertebrae)



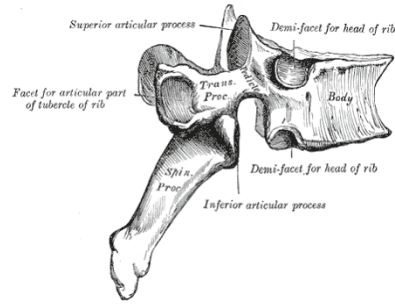

Irregular Bone

What TYPE
of bone is
this?
(patella)



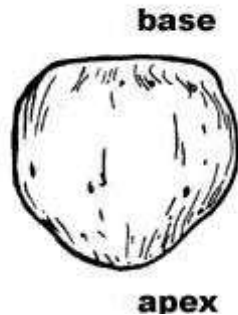

Sesamoid Bone

What part of
a long bone
is this?



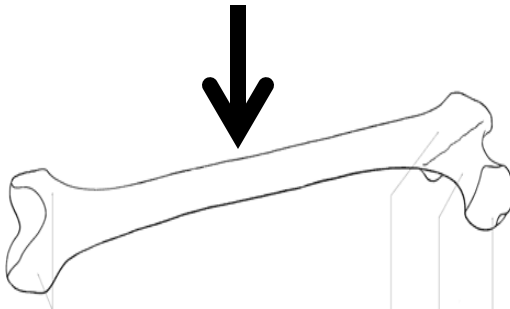

diaphysis

**What part of
a long bone
is this?**



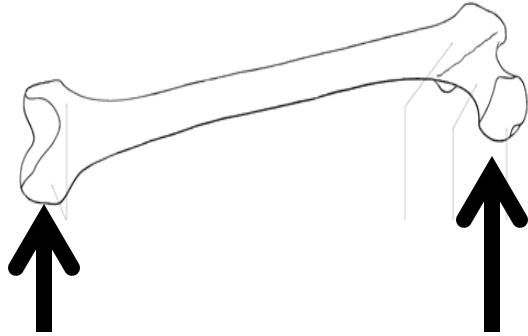

epiphysis

**What part of
a compact
bone is this?**



Haversian Canal

**What is the
shaded part
of this
bone?**



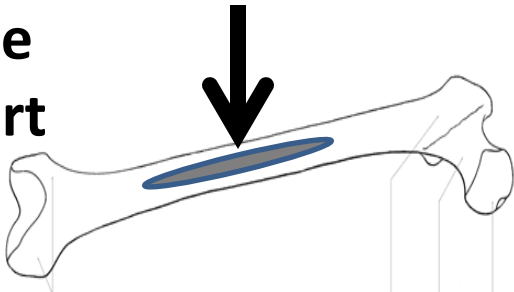

medullary cavity

**What part of
a long bone
is this?**



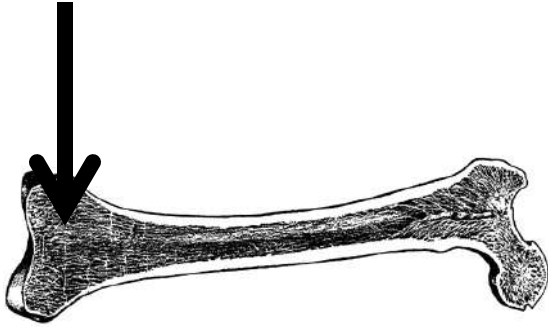

spongy bone

**What type
of joint is
this?**



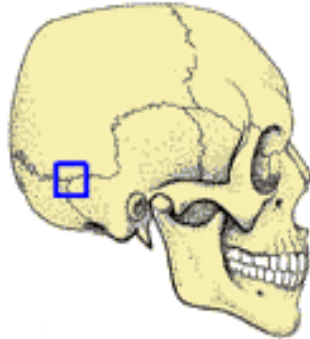

fibrous joint

**What type
of joint is
this?**



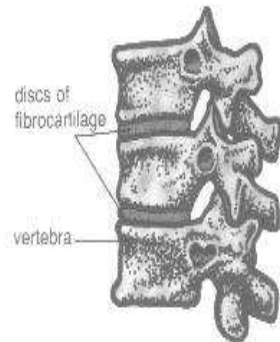

cartilaginous joint

**What type
of joint is
this?**



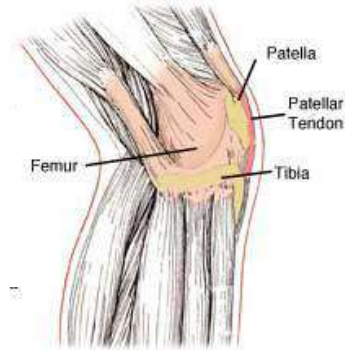

synovial joint

**What type
of synovial
joint is
this? (wrist)**



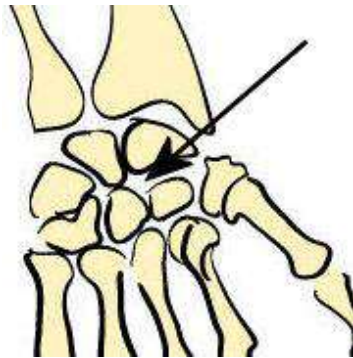

gliding joint

**What type
of synovial
joint is this?
(thumb)**



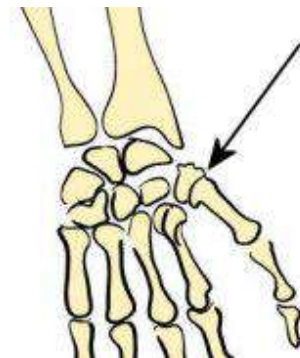

saddle joint

**What type
of synovial
joint is
this? (knee)**



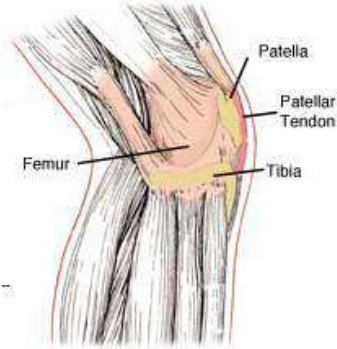

hinge joint

**What type of
synovial
joint is this?
(radius & ulna)**



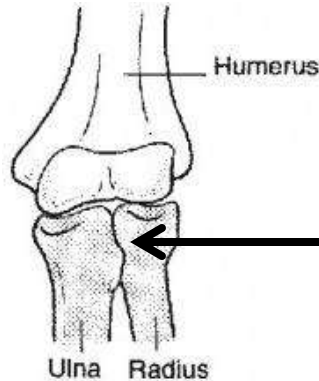

pivot joint

**What type
of synovial
joint is
this? (hip)**

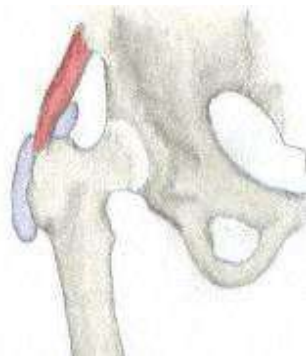

ball & socket joint

**What type
of fracture
is this?**



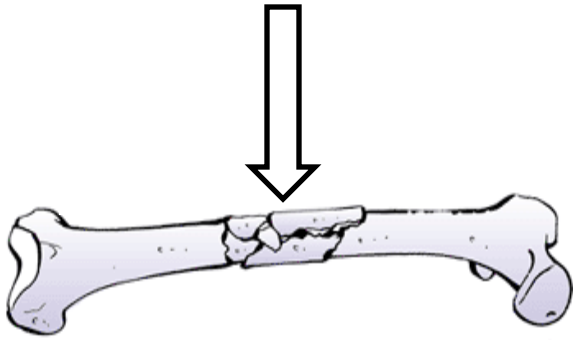

**comminuted
fracture**



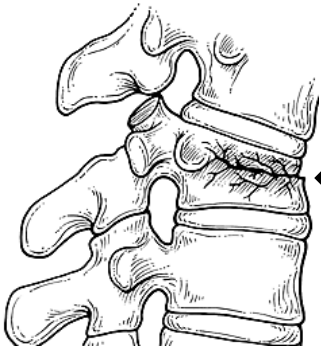

**What type
of fracture
is this?**

**compression
fracture**

**What type
of fracture
is this?**



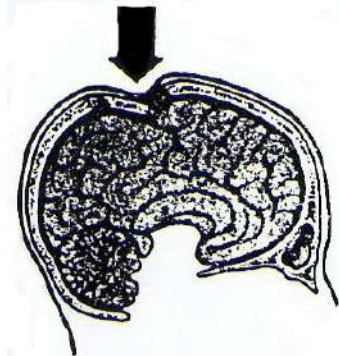

depressed fracture

impacted fracture



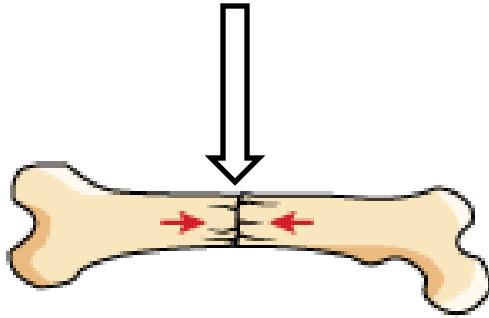

**What type
of fracture
is this?**

spiral fracture



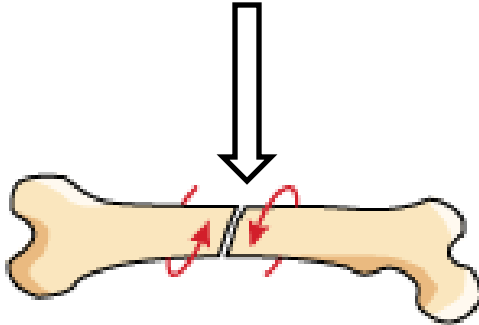

**What type
of fracture
is this?**

greenstick fracture



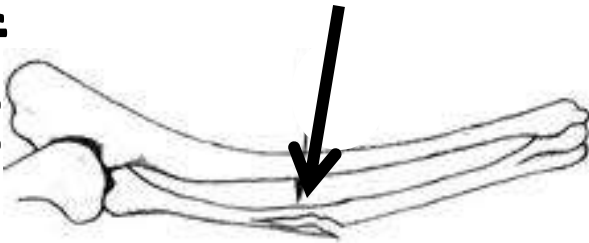

**What type
of fracture
is this?**

simple fracture

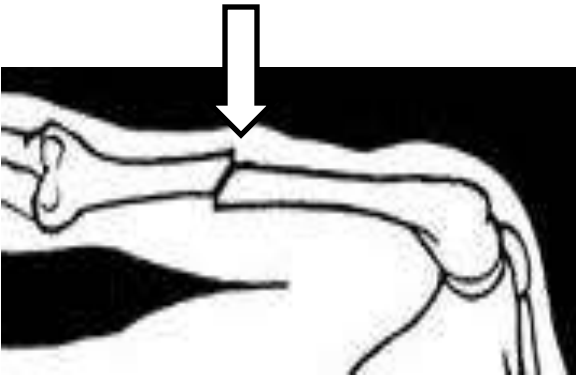

**What type
of fracture
is this?**

compound fracture



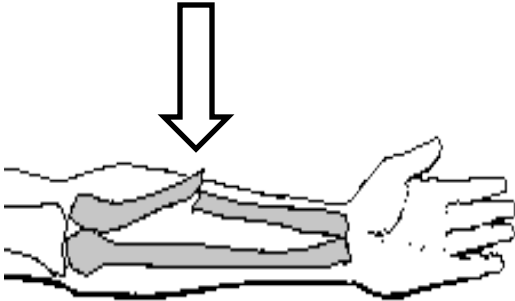

**What type
of fracture
is this?**



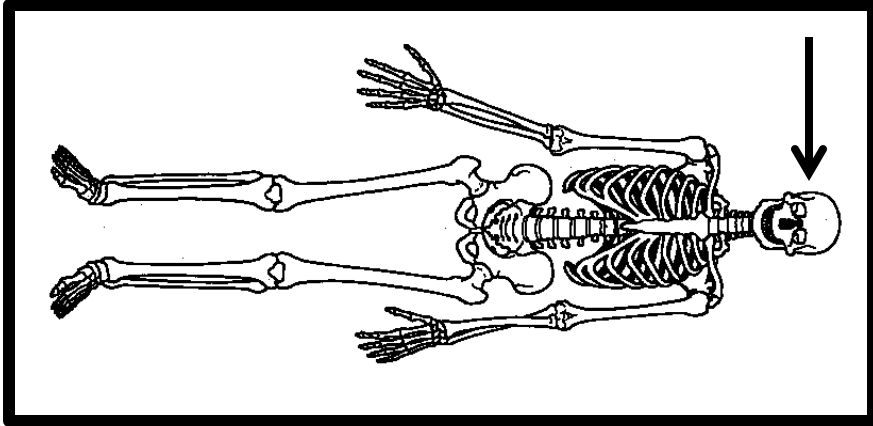

skull



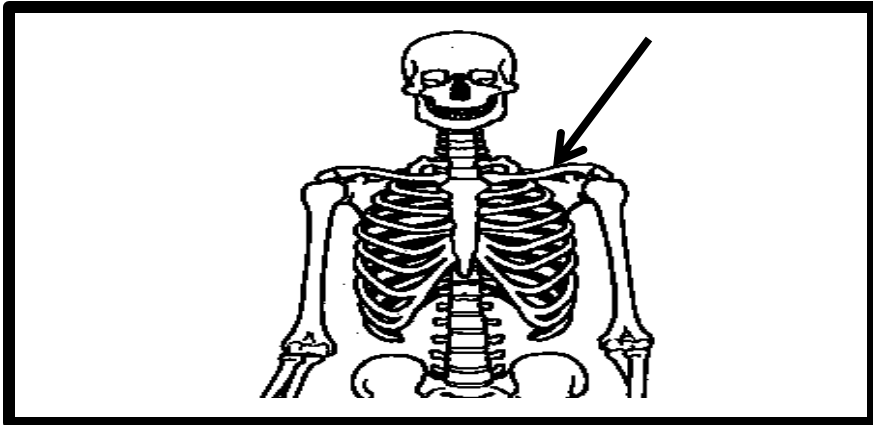

clavicle



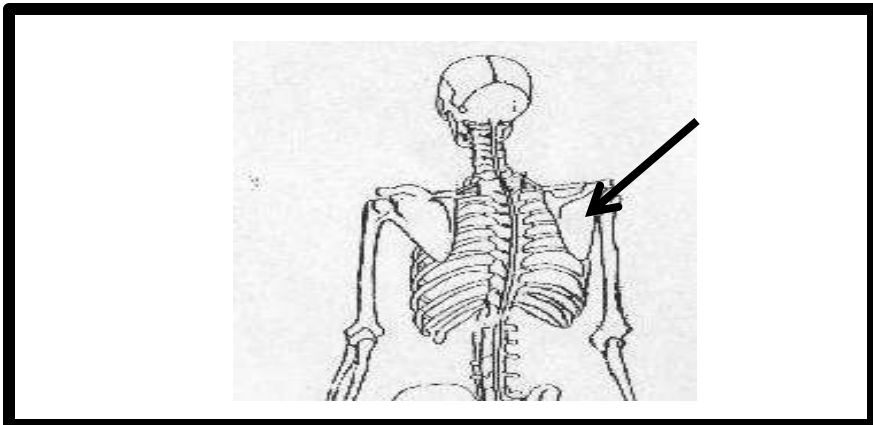

scapula



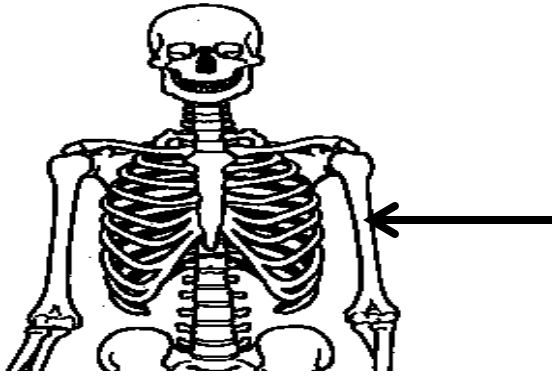

humerus



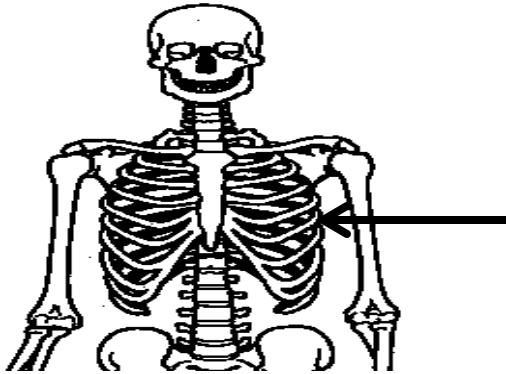

ribs



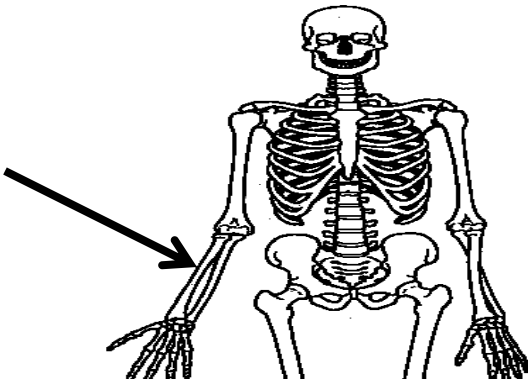

radius



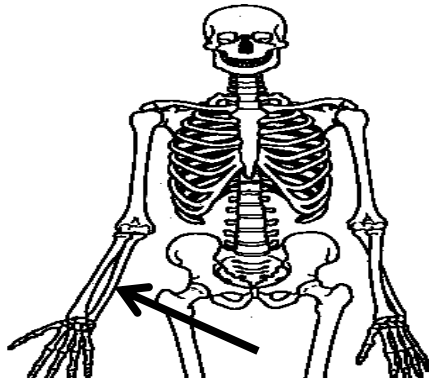

ulna



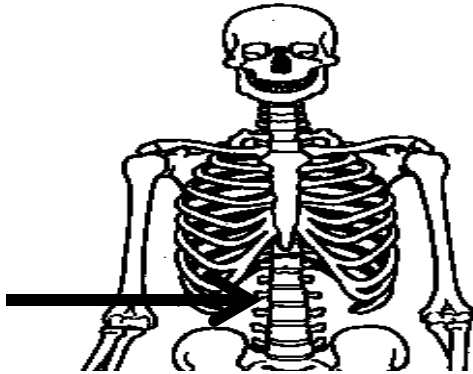

vertebrae



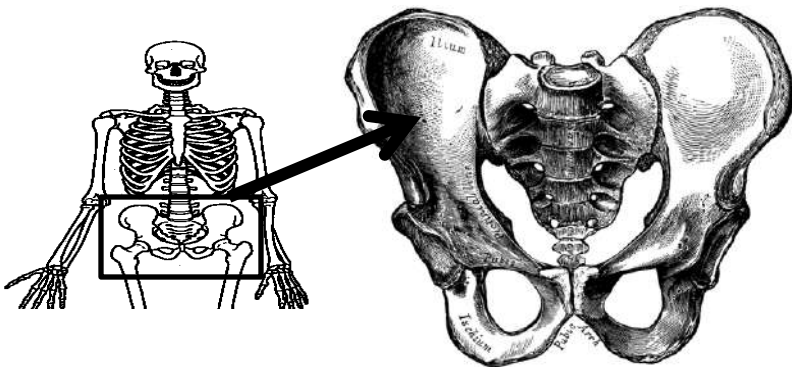

**coxal bone
(pelvis)**



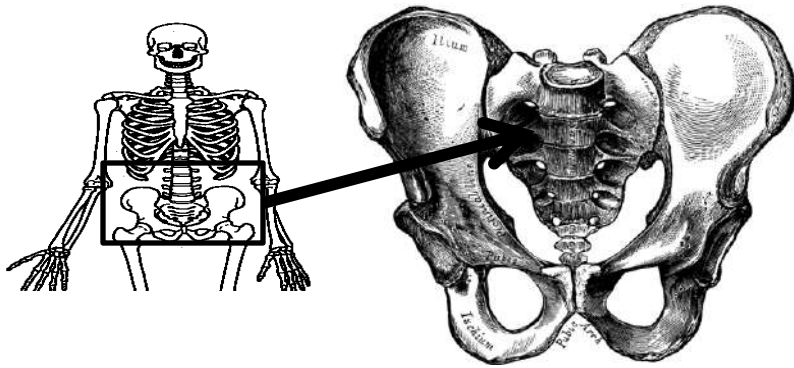

**sacrum
(pelvis)**



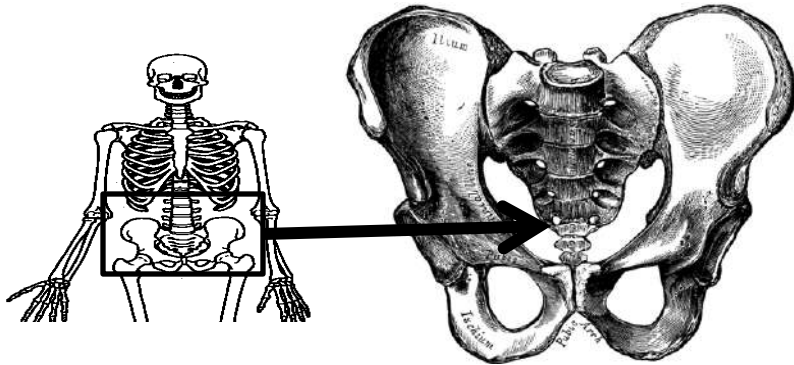

**coccyx
(pelvis)**



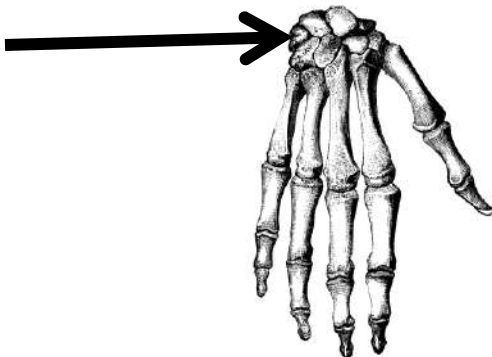

carpal bones



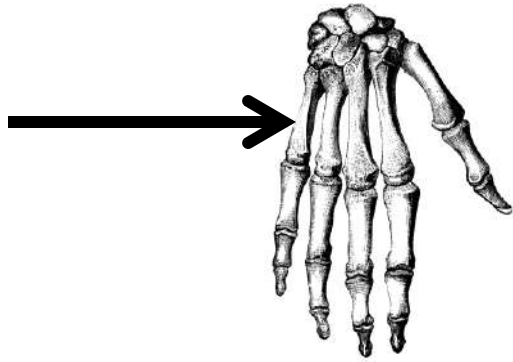

**metacarpal
bones**



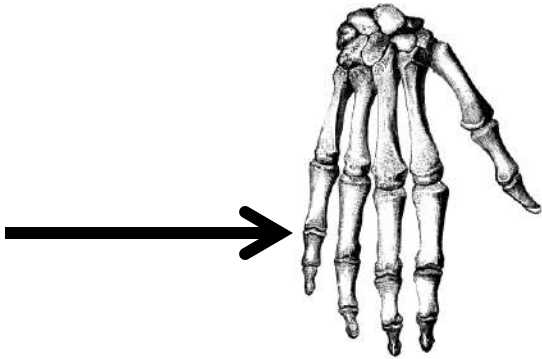

phalanges



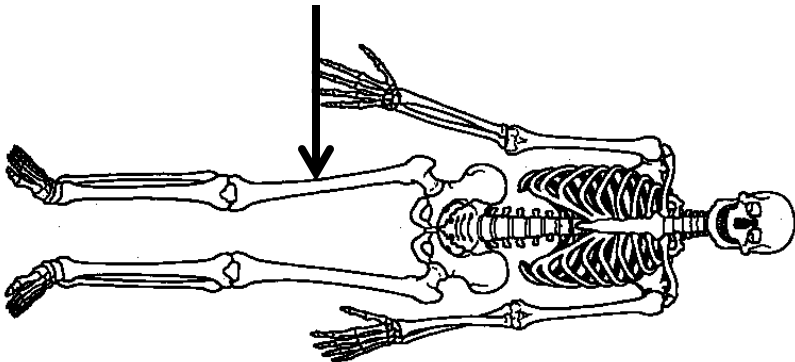

femur



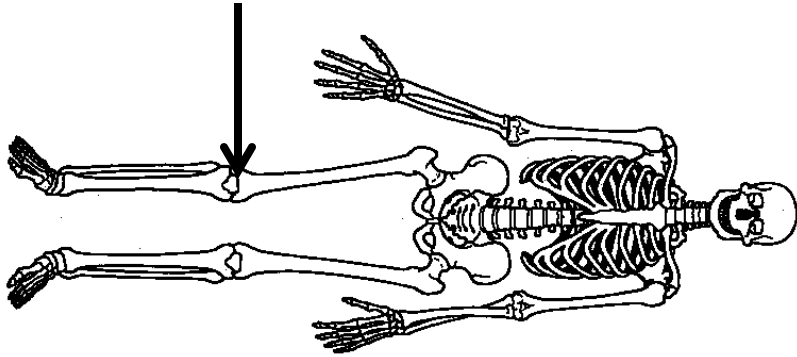

patella
(knee cap)



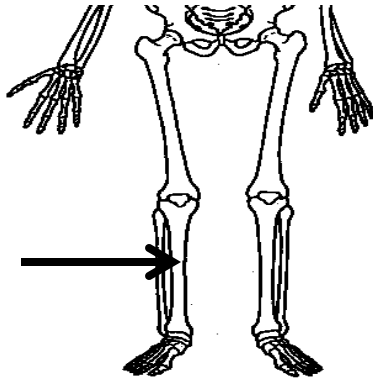

tibia



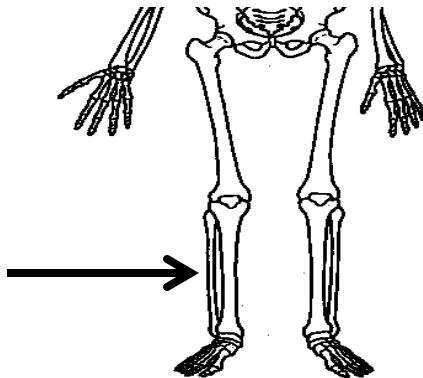

fibula



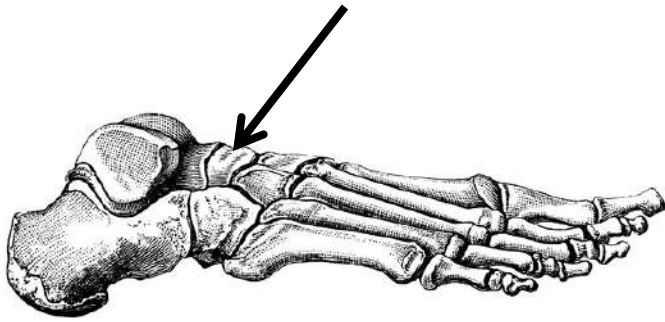

tarsal bones



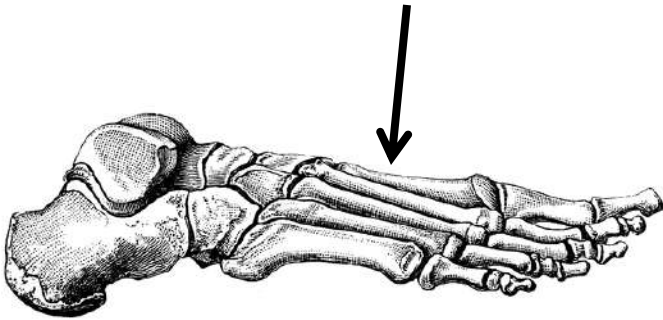

**metatarsal
bones**



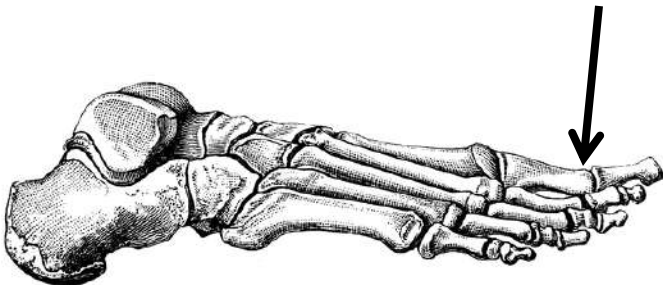

phalanges



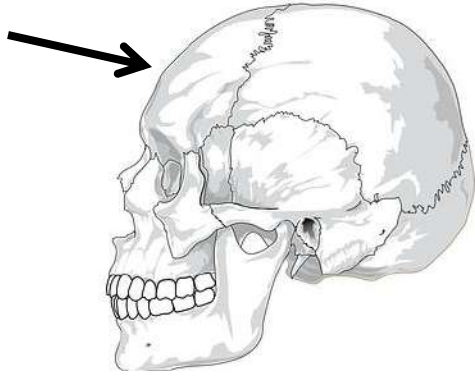

frontal bone



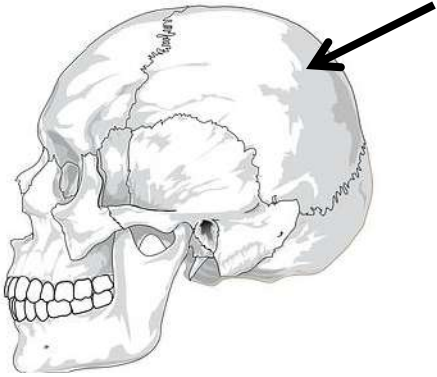

parietal bone



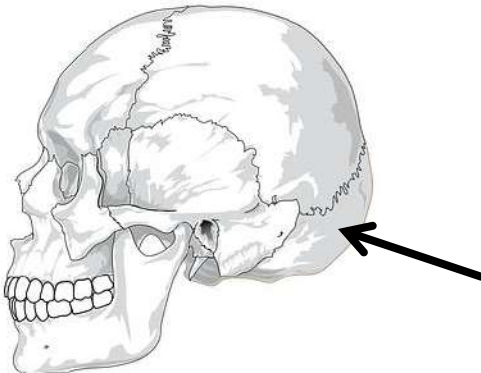

occipital bone



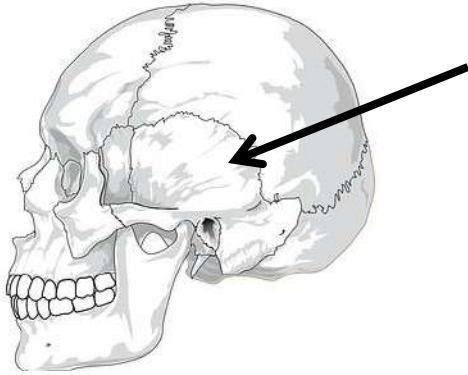

temporal bone



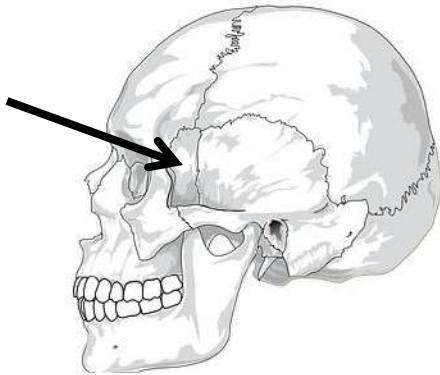

sphenoid bone



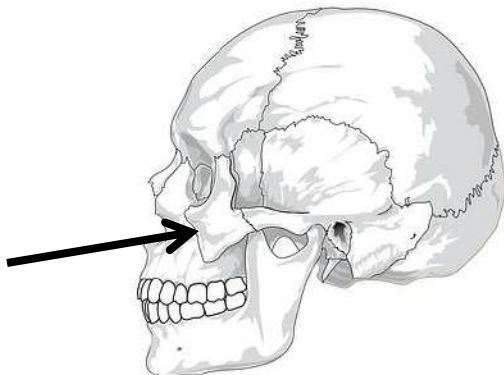

**zygomatic
bone**



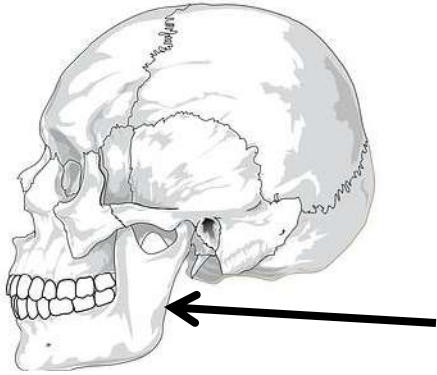

mandible



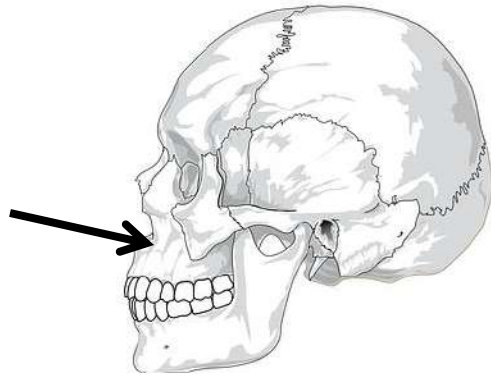

maxillary bone



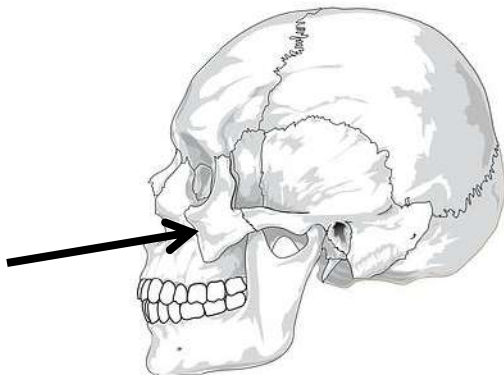

**zygomatic
bone**



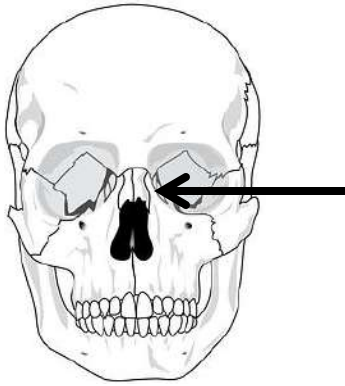

nasal bone



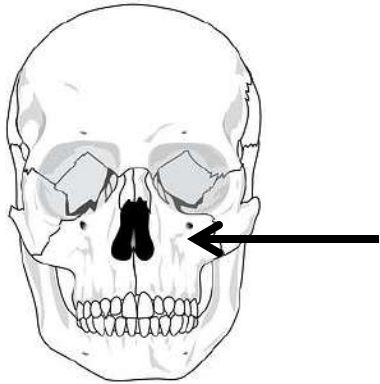

maxillary bone



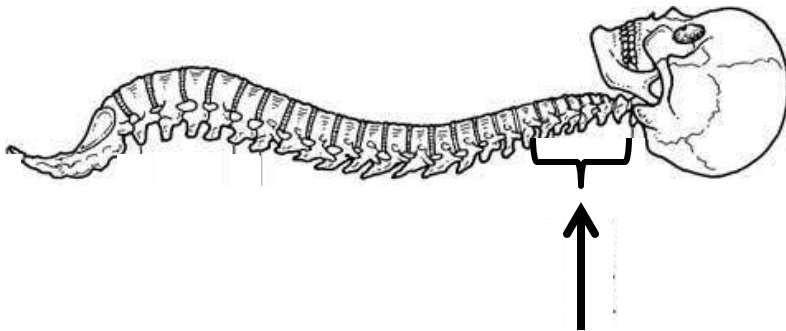

cervical spine



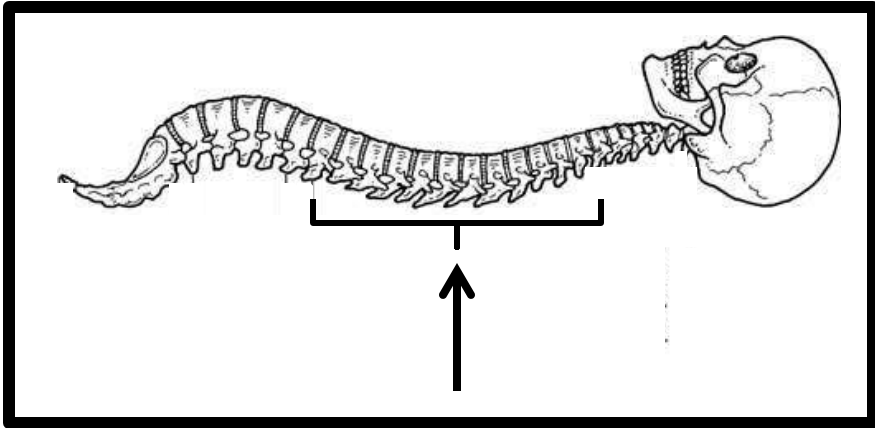

thoracic spine



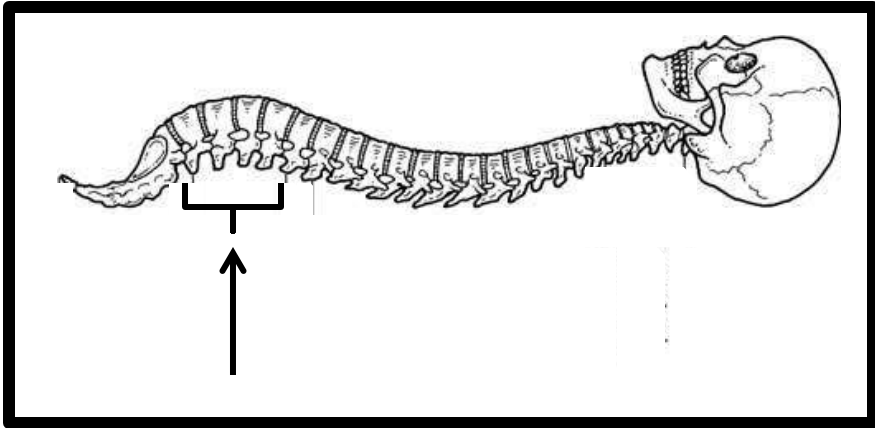

lumbar spine



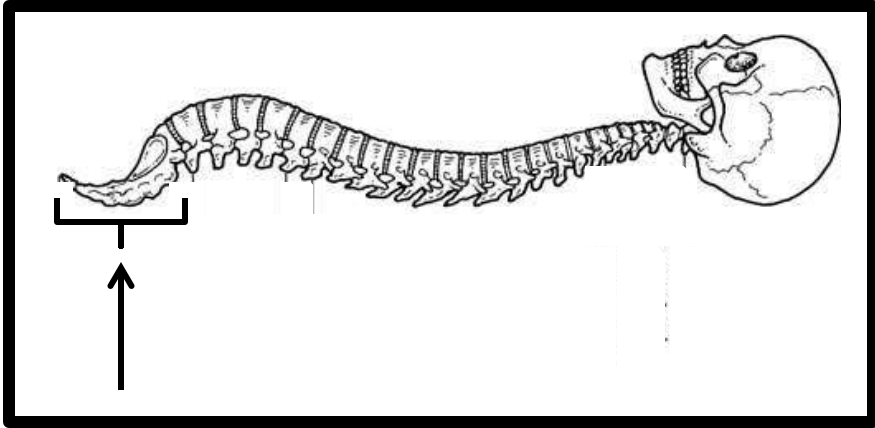

sacral spine