# Sheep Brain Practical

## Study Guide



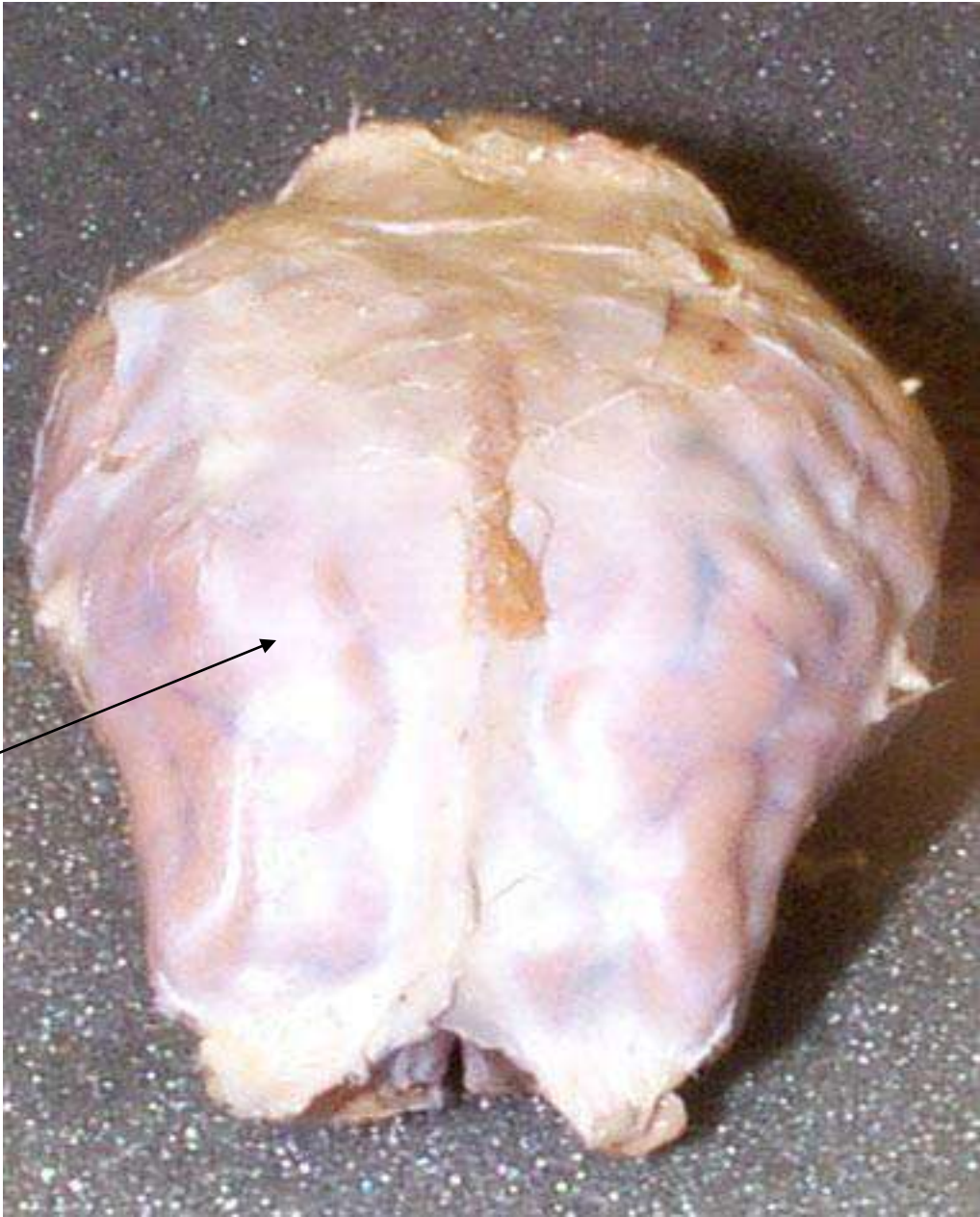

Dura  
Mater

Olfactory Bulb

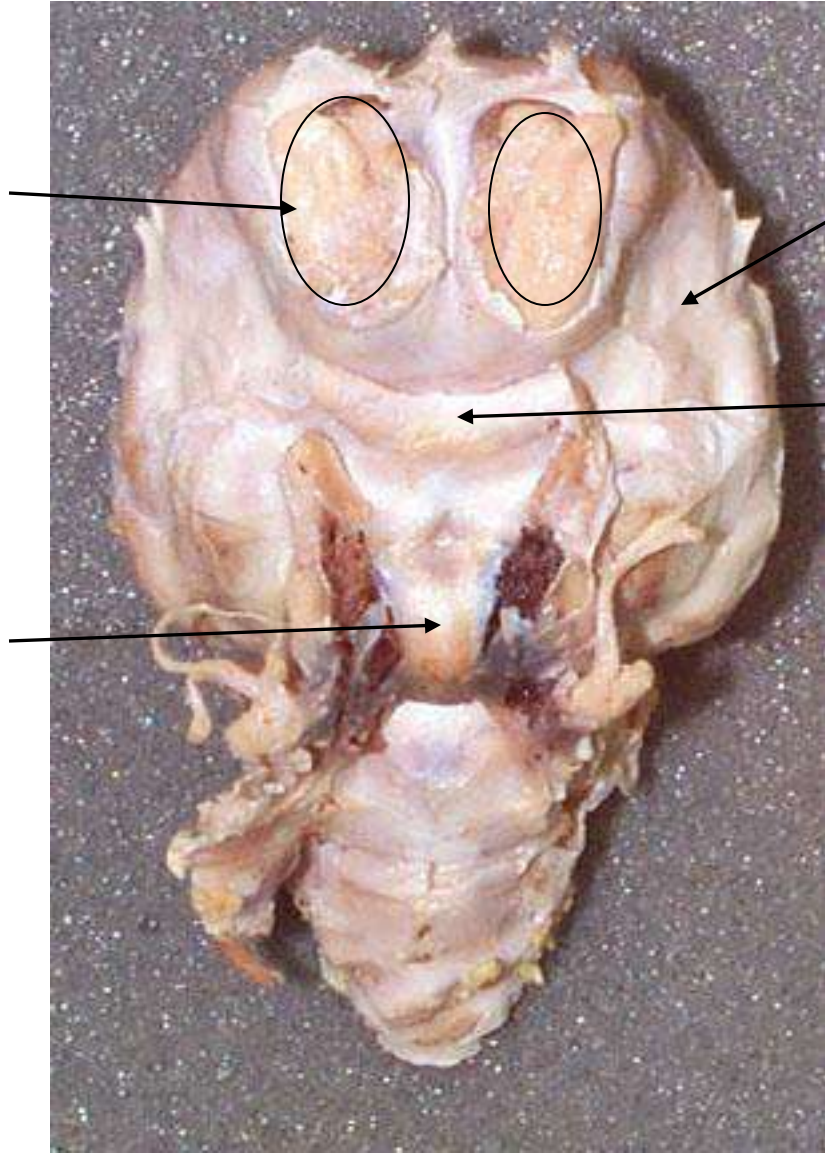

Dura Mater

Optic Chiasm

Pituitary Gland





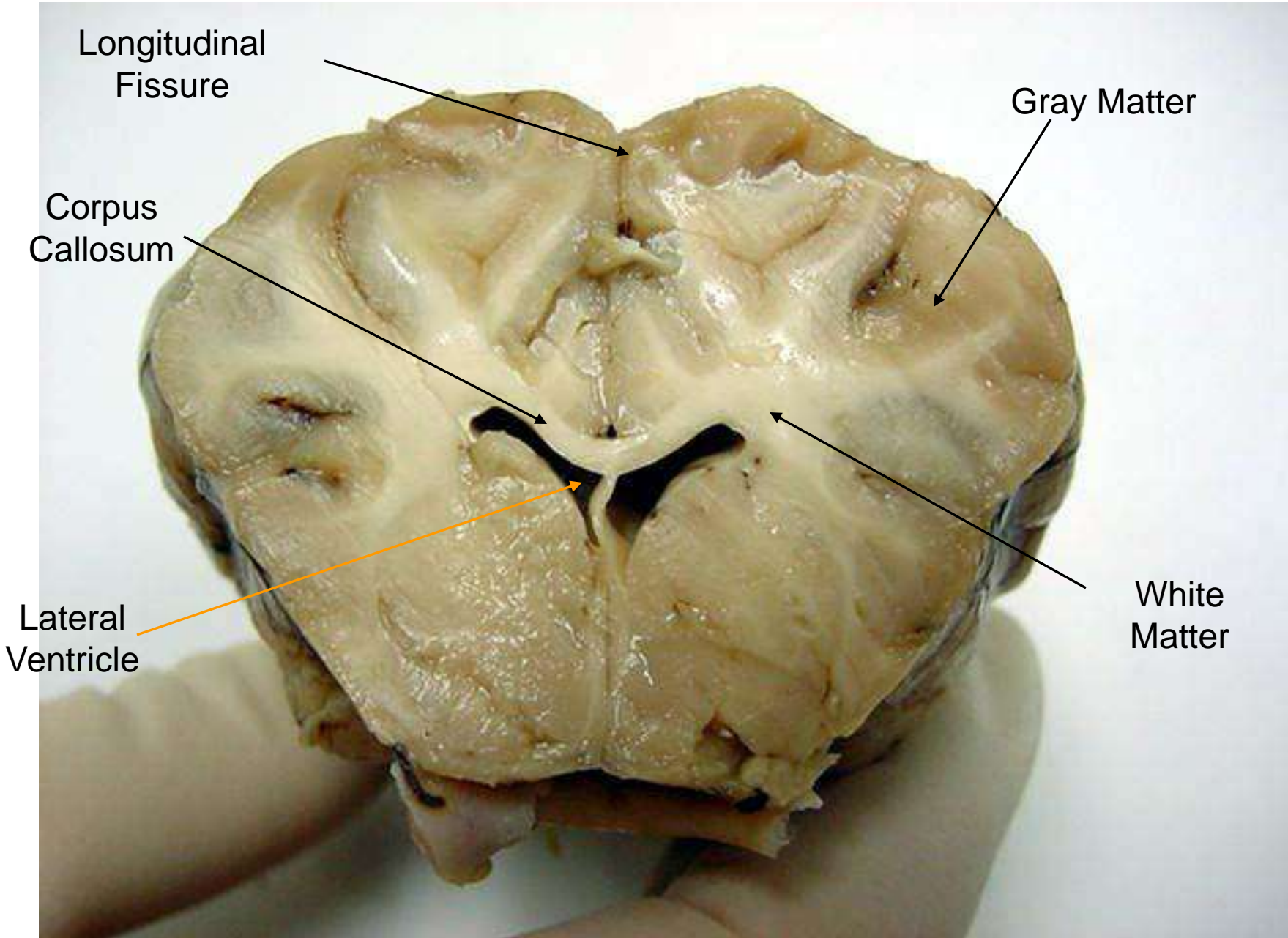

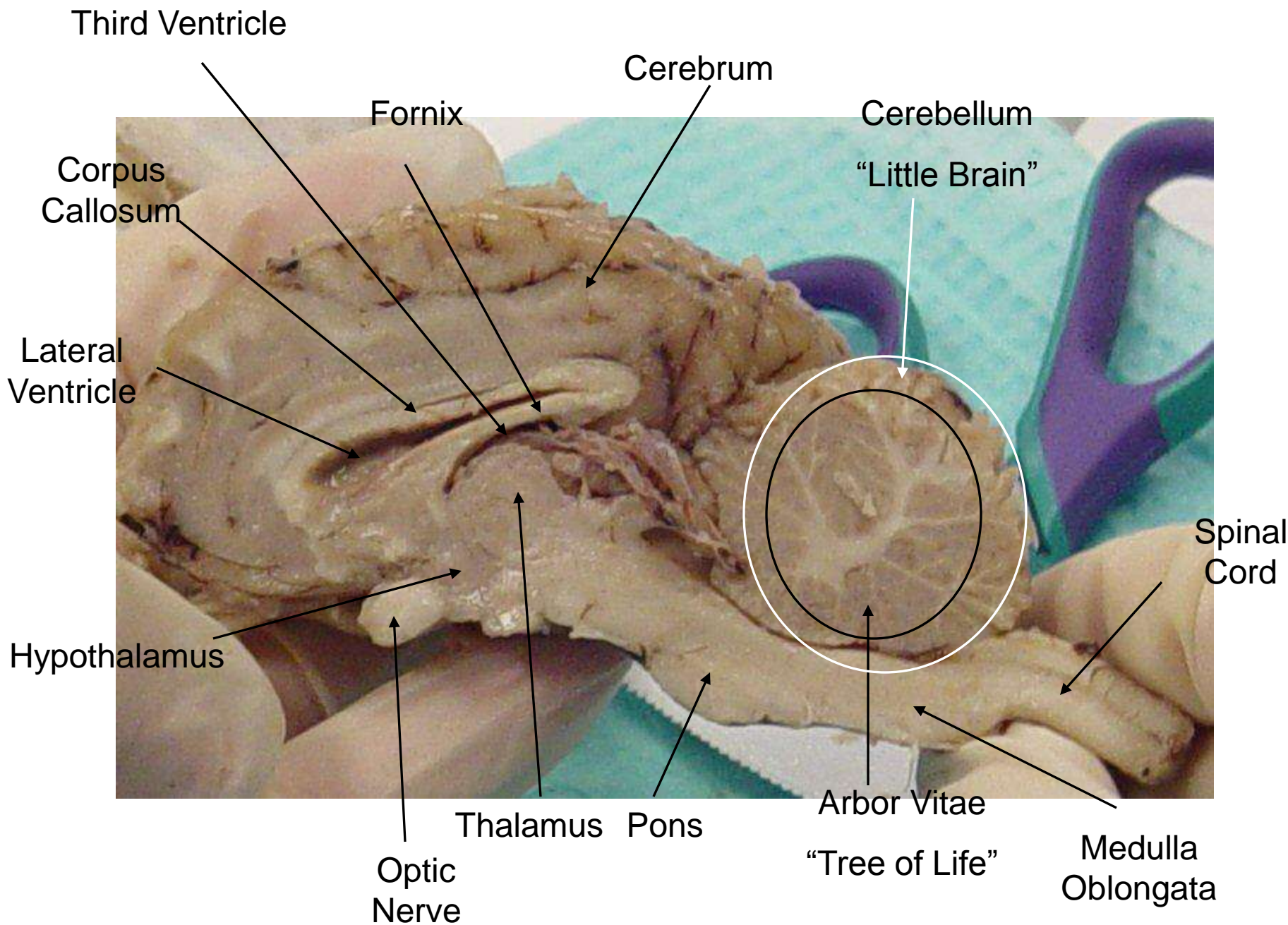

Longitudinal  
Fissure

Cerebrum –  
Left  
Hemisphere

Cerebrum –  
Right  
Hemisphere

Pineal  
Gland

Superior  
Colliculi

Inferior  
Colliculi

Cerebellum







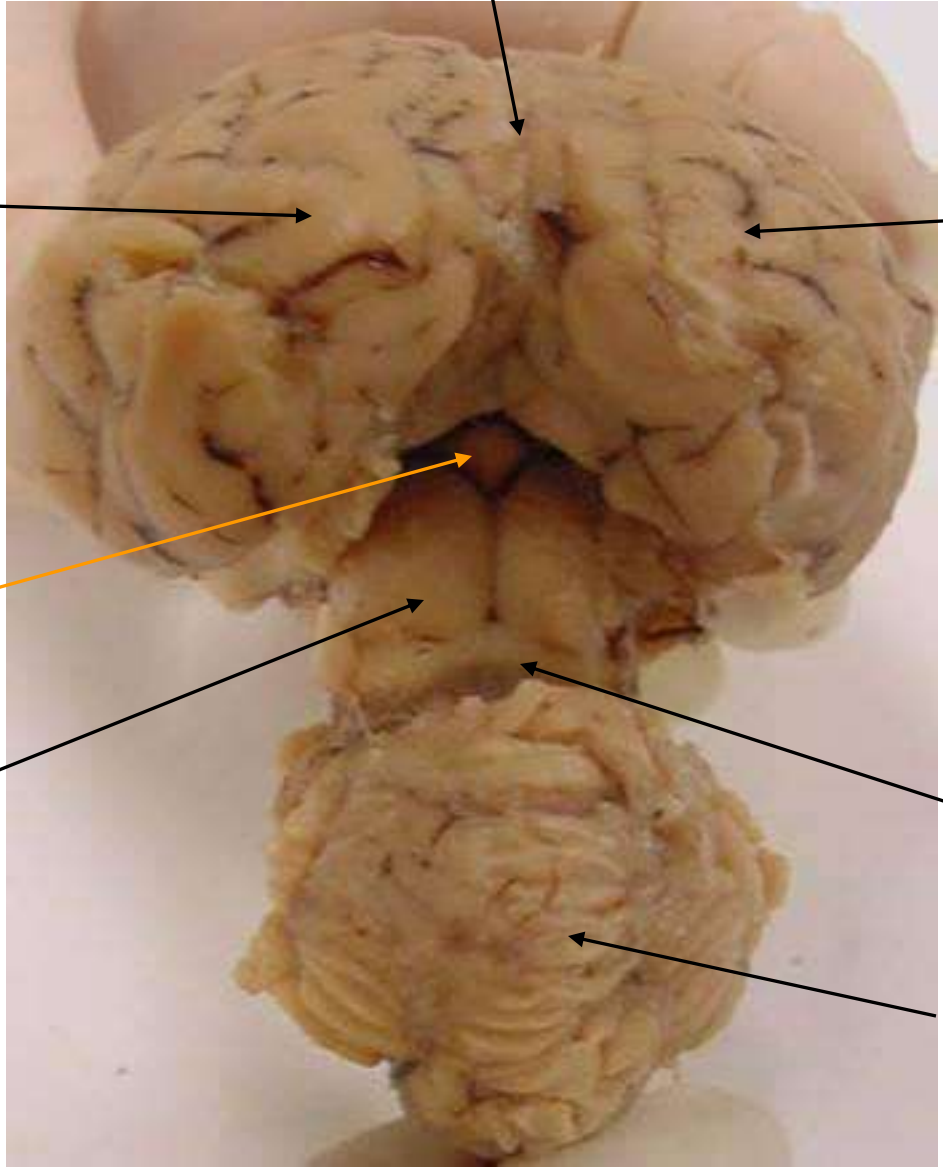

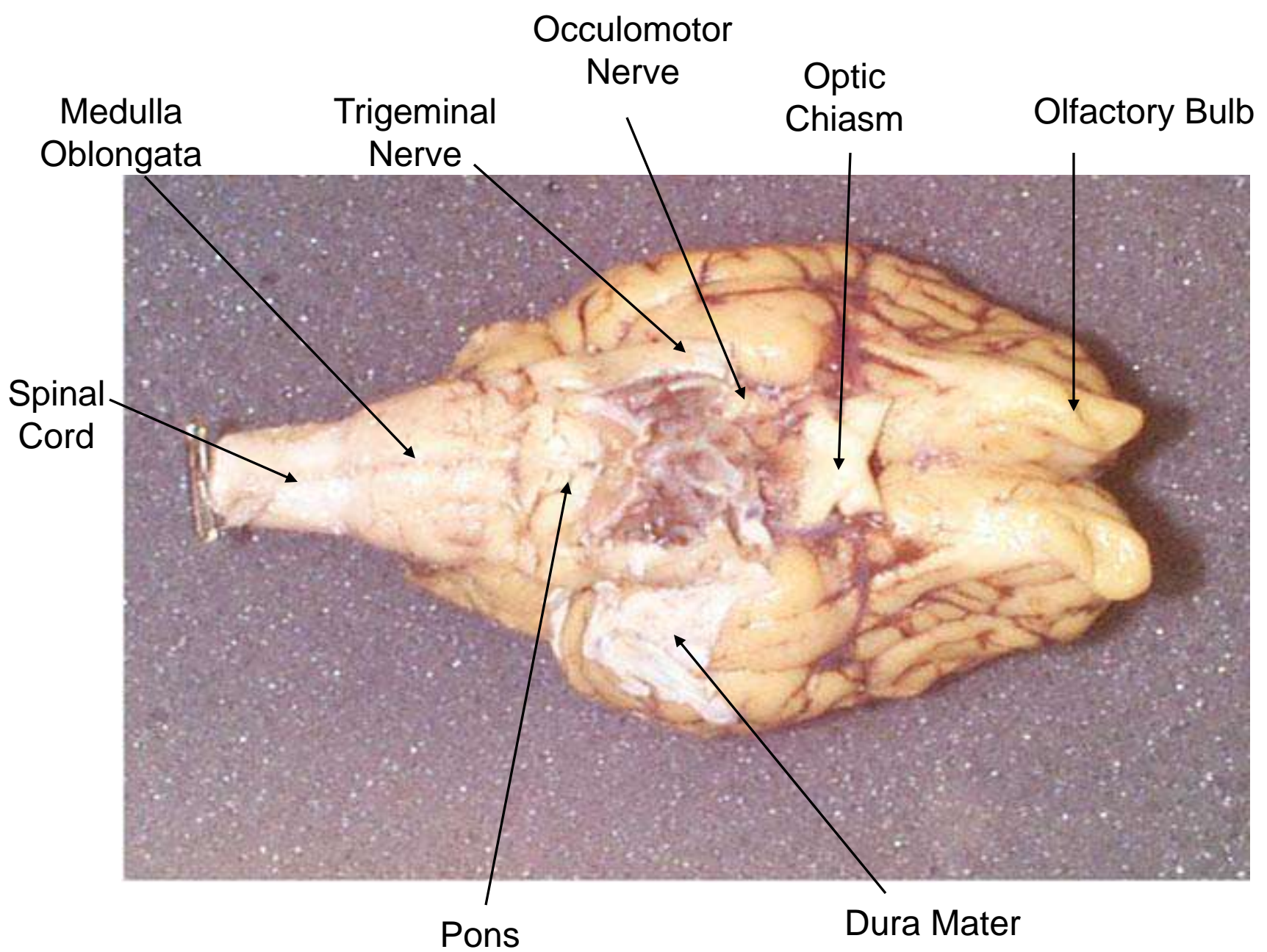

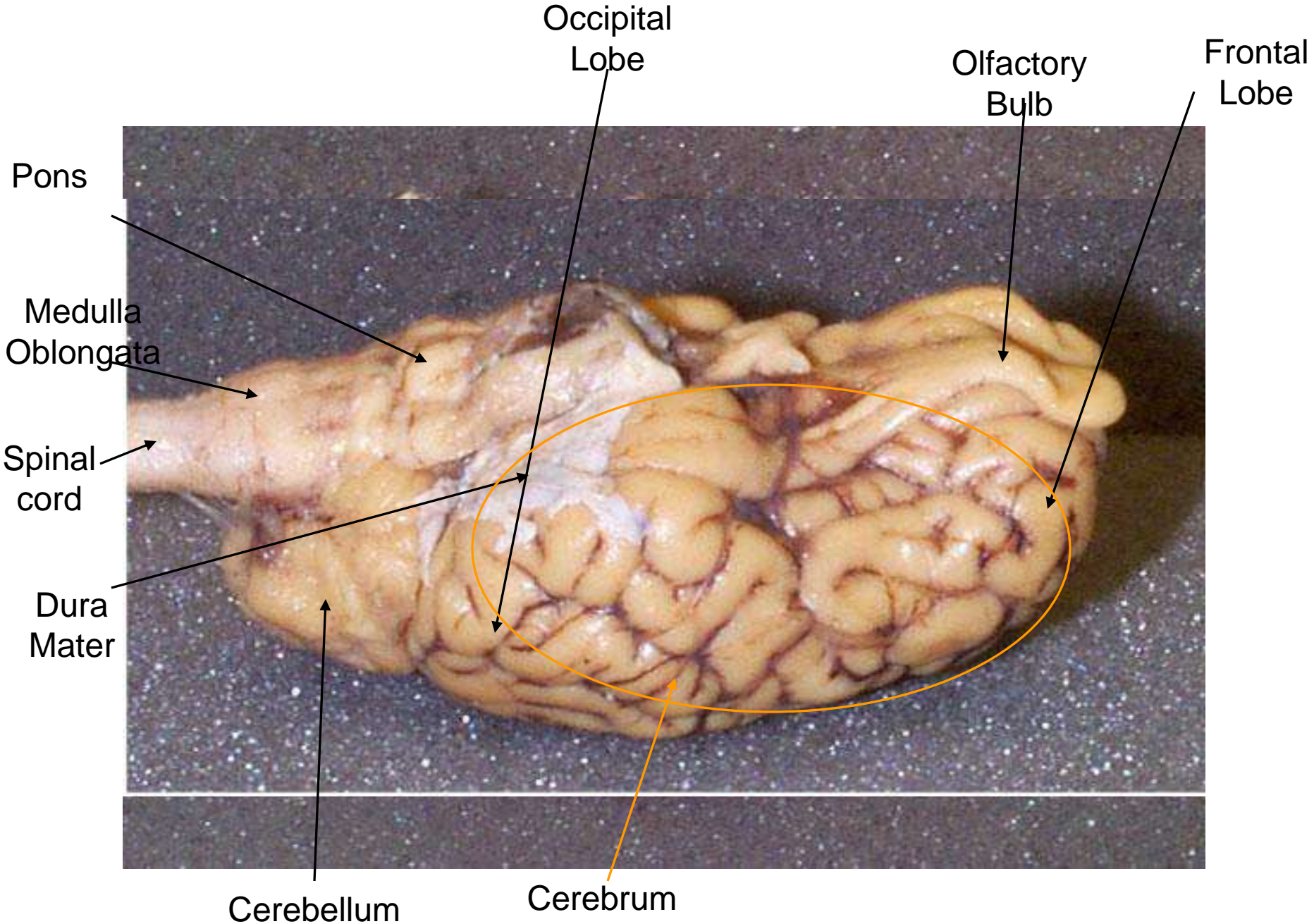

Occipital Lobe

Olfactory Bulb

Frontal Lobe

Pons

Medulla Oblongata

Spinal cord

Dura Mater

Cerebellum

Cerebrum



