

Contracture



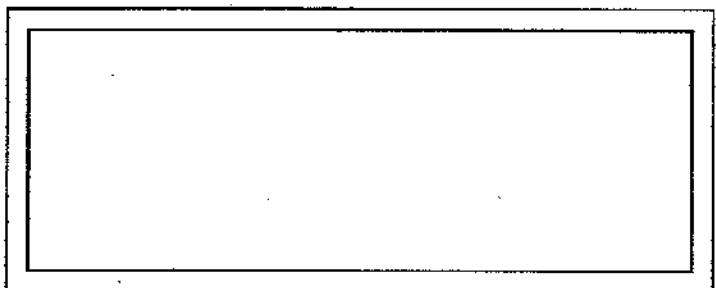
Atrophy



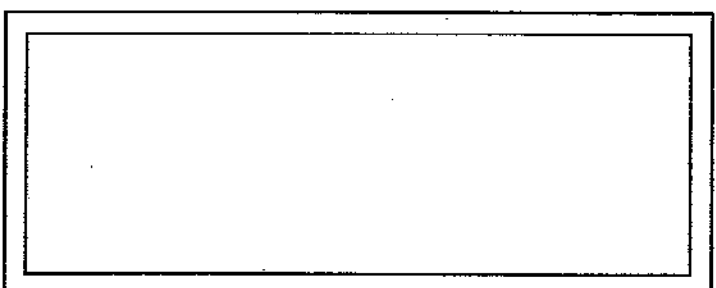
Strict Bedrest



Bedrest



**Bedrest with
commode privileges**



**Bedrest with
BRP**



Abduction



Adduction



Ambulation



Dorsiflexion



Extension



**External
Rotation**



Flexion



Footdrop



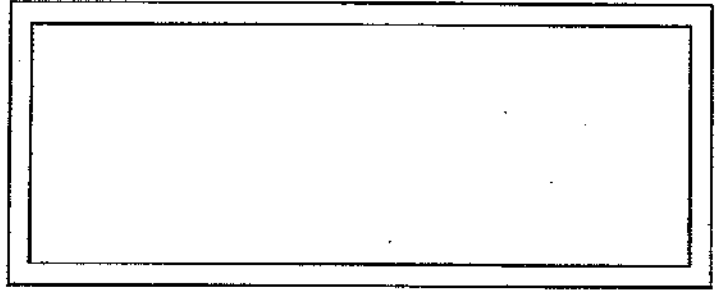

Hyperextension



**Internal
Rotation**



**Orthostatic
Hypotension**



**Plantar
Flexion**



Pronation



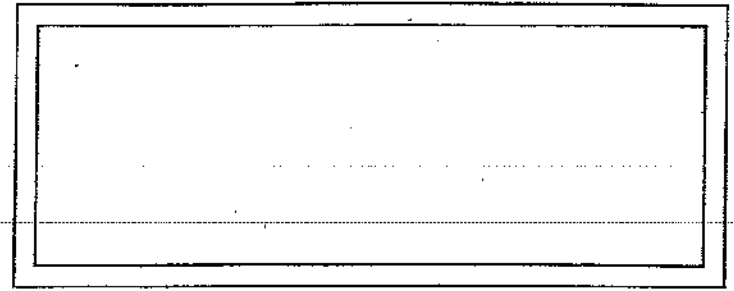

ROM



Rotation



Supination



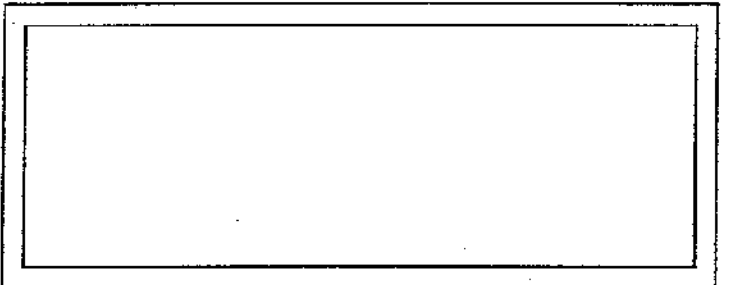

**Types of
ROM**



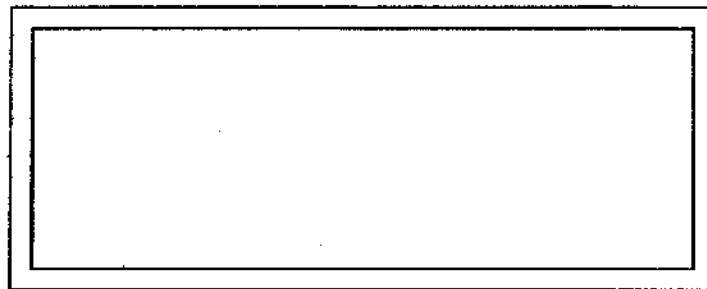

**Types of
Walking Aids**



ADLs



Disability



Prosthesis



Rehabilitation



**Restorative
Aide**



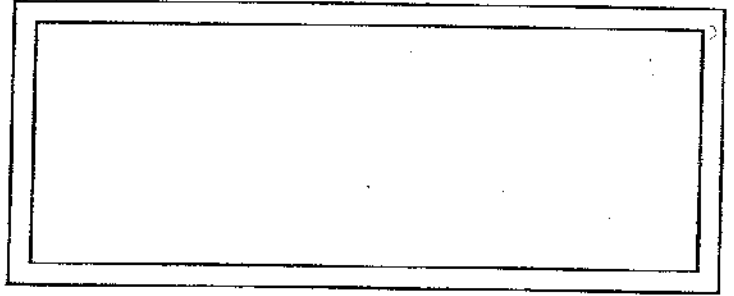
**Restorative
Nursing care**



How to promote
quality of life during
restorative care



Examples of physical
aspects of
rehabilitation



The Rehabilitation
team

